Emerging non-cancer applications of therapeutic ultrasound

Meaghan A. O'Reilly & Kullervo Hynynen

REVIEW ARTICLE

Emerging non-cancer applications of therapeutic ultrasound

Meaghan A. O'Reilly[1] & Kullervo Hynynen[1,2,3]

[1]Physical Sciences, Sunnybrook Research Institute, Toronto, [2]Department of Medical Biophysics, University of Toronto, and [3]Institute of Biomaterials and Biomedical Engineering, University of Toronto, Ontario, Canada

Abstract

Ultrasound therapy has been investigated for over half a century. Ultrasound can act on tissue through a variety of mechanisms, including thermal, shockwave and cavitation mechanisms, and through these can elicit different responses. Ultrasound therapy can provide a non-invasive or minimally invasive treatment option, and ultrasound technology has advanced to the point where devices can be developed to investigate a wide range of applications. This review focuses on non-cancer clinical applications of therapeutic ultrasound, with an emphasis on treatments that have recently reached clinical investigations, and preclinical research programmes that have great potential to impact patient care.

Introduction

There is an increasing trend towards the development of minimally invasive or non-invasive medical interventions. The motivation for this is obvious since these treatments result in shortened hospital stays and recovery times, minimal damage to surrounding healthy tissues and a reduced risk of infection. The therapeutic potential of ultrasound (US) has long been recognised, and it has become well established in physiotherapy applications [1] including fracture healing [2], and for specific applications such as lithotripsy for the dissolution of kidney stones [3]. However, many of the applications identified in early studies failed to advance into wider-spread use for a number of reasons including limitations of the existing ultrasound methods and competing technologies. For example, during the 1950s the Fry brothers treated over 100 patients for various neurological disorders using focused ultrasound (FUS) [4]. However, until the late 1990s it was considered impossible to focus ultrasound through the skull bone [5]. The need to create a skull window to apply the ultrasound prevented ultrasound brain treatments from being adopted in favour of existing techniques such as open surgery or deep brain stimulation. However, advances in ultrasound techniques have overcome many of the early limitations, rekindling interest in previously abandoned applications and fuelling the discovery of new ones.

There is a large body of work dedicated to the use of ultrasound for treating cancer, and several reviews exist on the topic [6,7]. There are also a growing number of non-cancer applications of therapeutic ultrasound. This review examines emerging applications of ultrasound for treatments of diseases and disorders other than cancer. Both treatments that are currently being investigated in humans and promising preclinical studies demonstrating novel applications will be reviewed.

Mechanisms of action

Ultrasound elicits a therapeutic effect through one of several mechanisms. The therapies discussed in this article can be broadly grouped into three categories (Figure 1): thermal therapies, shockwave therapies and cavitation mediated therapies, based on the dominant acting mechanism. Therapies may also be based on a combination of these. For example, thermal therapies may also use cavitation to enhance heating [8].

Thermal therapies can be of two types: hyperthermia or ablation. In hyperthermia longer ultrasound exposures are used to raise the temperature by a modest amount and maintain it for several minutes. Hyperthermia has been used as an adjuvant to radiation therapy [9] and for the release of drugs from thermally activated carriers [10]. Conversely, in ablation, short, higher power sonications are employed to induce a sharp temperature rise and rapidly necrose tissue.

Shockwave therapy uses very high pressure and short pulses to deliver a shockwave at the target. Shockwave therapy is well established for dissolution of stones [3] and is also widely used in physiotherapy [11]. A shock produces a high stress on the tissue at the focus and generates inertial cavitation [12,13].

Finally, cavitation-mediated therapies may make use of either stable or inertial cavitation, or both. Both stable and inertial cavitation enhance the therapeutic effects of ultrasound. However, in inertial cavitation the gas or vapour body collapses, which produces extreme local temperatures and pressures. So while stable cavitation can induce bioeffects

Correspondence: Meaghan O'Reilly, 2075 Bayview Avenue, Room C713, Toronto, Ontario, M4N 3M5, Canada. Tel: +1 416 480 5043. E-mail: moreilly@sri.utoronto.ca
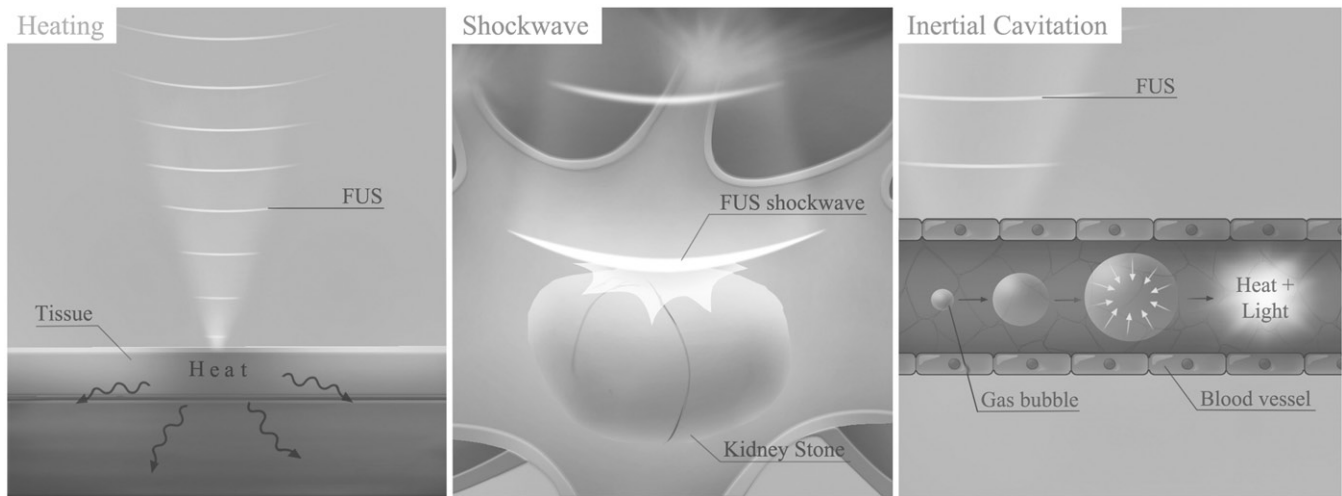
Figure 1. Illustration of different treatment types. From left to right: thermal, shockwave and cavitation-mediated. (Courtesy of H. Lin).
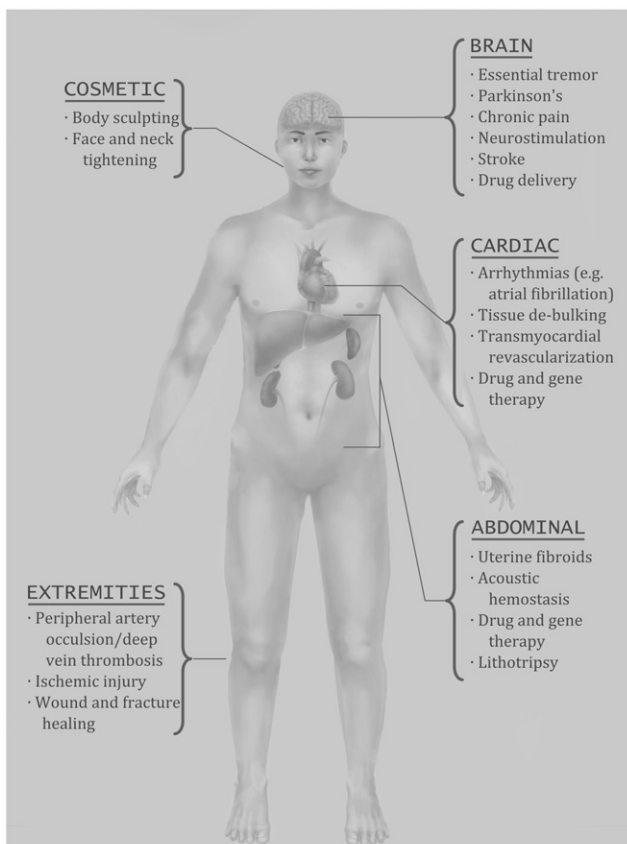

Figure 2. Some applications of therapeutic ultrasound. (Courtesy of H. Lin).

without permanent tissue changes, inertial cavitation is generally associated with at least some level of irreversible damage.

All three of these types of treatment are being investigated for clinical uses. In Figure 2 an illustration is shown highlighting some of the applications of therapeutic ultrasound. In the following sections specific applications of thermal, shockwave and cavitation-mediated treatments for different treatment targets (abdomen, cardiac, brain, extremities, cosmetic) are reviewed.

Abdominal

The most established new application of therapeutic ultrasound in the abdomen is for the treatment of uterine leiomyomas, or fibroids. Uterine fibroids are benign tumours that are diagnosed in approximately 25% of women [14]. Fibroids often occur in women of reproductive age and the only complete cure for symptomatic uterine fibroids is radical hysterectomy, which is invasive and does not allow future pregnancies [14]. Alternatives to hysterectomy exist, but are invasive, ineffective or do not preserve reproductive capabilities. Focused ultrasound ablation of uterine fibroids in patients was first reported by Tempany et al. [15], and regulatory approved MRI-guided devices for this procedure exist (e.g. Exablate2000, InSightec, Israel (CE-mark, US Food and Drug Administration (FDA)); Sonalleve, Philips, Netherlands (EU CE-mark)), which have been used to treat thousands of women over the past decade. Using MR-thermometry, the temperature rise induced at the focus can be mapped to ensure that target temperatures (60–70 °C) are achieved [15–17].

As a benign tumour, fibroids are an excellent target for MR-guided focused ultrasound since even partial volume ablation results in a reduction in pain and an improvement in symptom severity score [18]. While early studies were restricted to treating only 50% of the total volume due to safety concerns, recent studies ablating larger volumes have been performed without significant increase in the number of adverse effects [19]. Based on retrospective studies, pregnancy following focused ultrasound ablation of uterine fibroids appears to be safe [20]. The symptom relief has also been found to be lasting, with one study reporting 88% of patients with improved symptom relief at 12 months following treatment [21]. One approach in treating uterine fibroids is to target the supplying vessels [22], which may be particularly useful in highly vascularised fibroids where perfusion limits the achievable temperature elevation.

A recent study examining the cost-effectiveness of different treatments for uterine fibroids found MR-guided FUS to be more cost-effective than uterine artery embolisation or hysterectomy [23]. However, not all women are eligible for

MR-guided FUS, either because of clinical contraindications or because of anatomical limitations, such as fibroid volume or the presence of the bowel in the acoustic beam path [24,25]. Further, access to the technology remains largely limited to major centres.

Another interesting application of ultrasound in the abdomen is for acoustic haemostasis, the use of ultrasound to control active bleeding. Using HIFU to coagulate tissue, it has been shown in preclinical models that liver [26], splenic [27] and gastrointestinal (GI) bleeding [28] can be controlled, and thus there is great potential to use this technique to treat traumatic injuries. Although earlier studies relied on thermal mechanisms to induce haemostasis, haemostasis can also be induced at much lower acoustic powers using microbubble cavitation [29,30]. The work to date has focused on preclinical models; however, if a robust portable device can be developed this technique could have a drastic impact on the treatment of trauma patients, especially in remote settings such as the battlefield.

Finally, ultrasound-mediated drug and gene delivery has many potential applications in the abdomen. Microbubbles loaded with drugs or genes can be destroyed in the target organ to locally deliver therapeutics while reducing the concentration in peripheral organs. One interesting application that is currently being researched is gene delivery to the pancreas [31]. Using this method, pancreatic islets have been regenerated *in vivo* in rats [32], suggesting a potential role for ultrasound in the treatment of diabetes. However, payload microbubbles for delivering a therapeutic have not been investigated in humans, and in many applications in the abdomen direct injection can be used to attain high local drug concentrations. Further, microbubbles loaded with therapeutics are typically custom and not commercially available, and therapeutic uses of microbubbles in general remain 'off-label'.

Cardiac

In the heart there is one FDA approved ultrasound device for the treatment of atrial fibrillation (Epicor, St Jude Medical, Saint Paul, MN). The device is used intraoperatively to ablate tissue and disrupt the abnormal electrical circuits that cause atrial fibrillation, and many studies have reported positive outcomes using this device [33–35]. One major limitation of this device is that it is intraoperative and thus highly invasive. There is also significant competition with traditional surgery and other ablation methods, such as RF, which has limited broad clinical adoption of the device.

The heart is a challenging target for non-invasive or minimally invasive ablation because of the motion of the cardiac cycle and its position behind the rib cage, which limits the available acoustic window for an extracorporeal approach. A catheter HIFU device exists (ProRhythm, New York) and has been investigated in humans for treating atrial fibrillation [36,37]. The HIFU catheter device was expected to be an improvement over RF ablation for pulmonary vein isolation, producing more uniform lesions and reducing the risk of thrombus development. However, serious safety concerns due to the potential for oesophageal heating leading to atrial-to-oesophageal fistula have prevented further

advancement of this technique. Following a patient death [38] changes were made to the device to bring the ultrasound focus closer to the catheter and reduce heating at the oesophagus [37]. Despite this, and the implementation of a safety algorithm to reduce the ultrasound duty cycle as the oesophageal temperature approached 40 °C and terminate the ultrasound if the oesophageal temperature was above 40 °C, another patient death due to atrial-to-oesophageal fistula occurred [39]. As a result of the safety concerns, this device is no longer in clinical use. Transoesophageal devices which focus the ultrasound energy away from the oesophageal wall, thereby minimising potential heating, may provide an alternative to endocardial catheter ablations that is still minimally invasive. These devices have been investigated numerically [40,41] and in preclinical animal models [42,43]. Transthoracic cardiac ablations in canine models have also been demonstrated [44,45].

Cardiac ablation using ultrasound has been most widely investigated for treating atrial fibrillation, but can also be used for ablations to treat other cardiac arrhythmias, such as ventricular tachycardia [46]. Recently an epicardial catheter device has been investigated in swine [47], and an MR-compatible endocardial catheter has been developed and investigated in *ex vivo* tissues for tissue ablation monitored by MR thermometry [48] (Figure 3). Endocardial RF catheter ablation for treating ventricular arrhythmias is very well established, but ablating targets deep in the heart wall or located behind scar tissue remains a challenge [49]. HIFU has the potential to be more effective in these cases, which could allow it to compete with RF.

Another proposed cardiac application of ultrasound is as an alternative to laser for transmyocardial revascularisation. This has been investigated using the ultrasound to vaporise channels and cavities in the cardiac muscle [50]. However, more recently extracorporeal shockwave therapy instead of tissue vaporisation has been proposed for this application [51]. In swine, shockwave therapy has been shown to up-regulate vascular endothelial growth factors, which is believed to be one of the mechanisms through which it promotes angiogenesis [52]. In patients with ischaemic heart failure [53] and ischaemia induced by coronary artery disease [54], shockwave therapy has produced positive results, improving angina scores [53,54], perfusion [53] and left ventricular function [53]. Shockwave therapy can also elicit other beneficial responses from tissue. Low-energy shockwaves have been used to precondition the heart tissue prior to cell therapy to improve the left ventricular ejection fraction in chronic heart failure patients [55]. Based on work in animal models, the shockwaves appear to increase expression of chemoattractants [56], resulting in improved attraction of cells to the pre-treated tissue. Shockwave therapy is an attractive intervention because it is non-invasive and can be used for patients who are ineligible for other treatments. Two devices (Storz Medical, Switzerland and Medispec, USA) are currently CE approved for cardiac extracorporeal shockwave applications.

There are also a number of other non-thermal cardiac applications. Microablation of the cardiac muscle using microbubbles has been proposed for tissue reduction therapy for patients with hypertrophic cardiomyopathy [57], and the

Figure 3. (Left) Magnitude MRI image showing a steerable, MR-compatible endo-vascular HIFU catheter in an *ex vivo* porcine heart (white ellipse indicates catheter tip). (Right) MR thermometry image in a plane normal to the catheter tip showing the temperature rise in the heart wall. Courtesy of M. Carias.
mechanical fragmentation of the tissue using very short high intensity pulses, or histotripsy, may also have applications in tissue debulking [58]. In both cases these are cavitation-mediated processes. Drug and gene therapy, using the targeted destruction of payload microbubbles to deliver drugs and genes to the heart also relies on cavitation. One example of this is the delivery of agents to repair ischaemic damage resulting from myocardial infarction. Delivery of stem-cell factor [59,60] and stromal cell-derived factor [60] genes to the heart has been successful in promoting angiogenesis [59] and improving perfusion and heart function [60] in small animal models.

Shockwave and cavitation-mediated therapies have great potential in cardiac applications, but cavitation events in the heart can also produce premature complexes [61–63]. This can be seen as both a negative and positive effect. For example, when a contrast agent is used the pressure threshold for inducing these events is significantly reduced [62,63], which is an important safety consideration for diagnostic imaging. However, it has also been shown in animal models that ultrasound can be used to pace the heart [64,65]. Extracorporeal ultrasound could provide a non-invasive means for temporary cardiac pacing, providing an alternative to catheter, transcutaneous or epicardial pacing methods [65]. However, premature complexes resulting from ultrasound exposure have been linked to cardiomyocyte death [63], and it remains to be seen whether ultrasound pacing would be safe over an extended period, or whether it would remain effective.

Brain

The number of potential therapeutic applications of ultrasound in the brain continues to grow at a rapid rate as the potential of this method becomes more widely recognised. The adoption of phased array technology allowed a sharp ultrasound focus to be produced in spite of the sound aberrating effects of the skull bone [5,66,67], and the design of large aperture arrays [68,69] solved the skull heating problem, making thermal ablation of central brain targets feasible. Figure 4 shows an illustration of a treatment set-up for brain therapy with a large aperture array. A commercial clinical prototype array exists (ExAblate4000, InSightec) which operates at 650 kHz and has now been used for
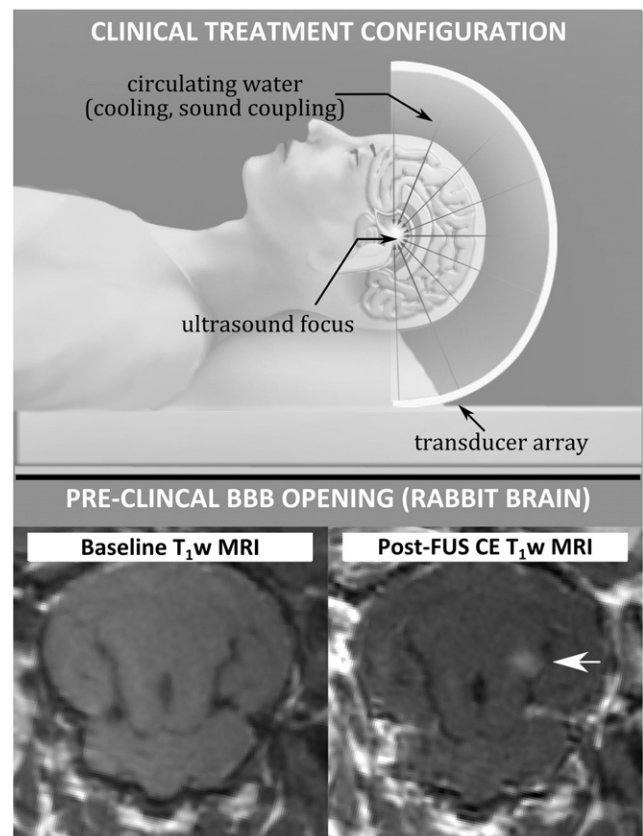

Figure 4. (Top) Treatment set-up for ultrasound therapy using a large aperture array (Courtesy of H. Lin). (Bottom) Baseline axial T_1-weighted MRI of a rabbit brain, and corresponding post-FUS, contrast-enhanced image showing enhancement indicating disruption of the BBB at the treated location (arrow).

non-invasive brain ablation treatments in patients. The first reported functional neurosurgery application for this device was for the treatment of chronic pain [70], and good pain relief at 1-year follow-up has been reported [71]. In these first patients there was one reported complication of bleeding, which resulted in the addition of cavitation monitoring for future treatments with this device [71]. The ExAblate4000 has been used for the treatment of essential tremor [72,73] which, similar to the treatment of chronic pain, involves targeting a portion of the thalamus for ablation. Excellent reduction in the tremor on the treated side has been reported, and the most

commonly reported adverse effect appears to be persistent paresthesias [72,73]. A multi-centre trial is currently under-way which should provide a more complete safety profile for this technique. This approach has been used in a small study with Parkinson's patients in Switzerland [74] and a trial has also begun at the University of Virginia and the Swedish Medical Center in Seattle, Washington, USA.

The use of ultrasound for the treatment of ischaemic stroke is another application that has been clinically investigated. Ultrasound can enhance the effects of lytic agents and has been investigated in humans in conjunction with tissue plasminogen activator (tPA) to increase its effectiveness [75–77]. These studies pre-date the use of large aperture phased arrays, and so the ultrasound was applied through the narrow temporal windows of the skull. However, one study that used low frequency planar ultrasound combined with tPA reported an increased risk of haemorrhage [76], and tPA alone has been associated with an increased risk of haemorrhage [78]. Researchers have thus sought to use ultrasound in the absence of a lytic agent to break down clots. Thus far, approaches using ultrasound alone [79,80], as well as ultrasound combined with microbubbles [81], have shown potential for targeted recanalisation of vessels in the brain. A recent study used perfluorocarbon droplets instead of microbubbles to facilitate clot breakdown [82]. The addition of droplets greatly reduced the power required to recanalise vessels in a rabbit model, compared with ultrasound alone [82], and since droplets only interact with the applied ultrasound where they are vaporised, they may reduce the risk of off-focus effects compared with microbubbles. The mechanism for the clot dissolution by ultrasound, or sonothrombolysis, is thought to be inertial cavitation [83]. The treatment of intracranial haemorrhage using MRI-guided focused ultrasound has also been investigated in animal models using FUS to dissolve large volume clots [84]. If the safety and effectiveness of sonothrombolysis using HIFU can be shown to meet acceptable standards for clinical investigations, there will still be a great challenge in making the technology accessible enough for it to be adopted into routine care. This is particularly an issue for the treatment of ischaemic stroke, where there is a very limited time window for treatment following the stroke onset where permanent damage may be avoided.

Recent studies in rodents have used ultrasound to deliver genes [85] and erythropoietin (EPO) [86] to treat ischaemic injury resulting from stroke. This is just one of many potential applications of drug delivery in the brain, a topic which has been heavily investigated in preclinical models. The presence of the blood–brain barrier (BBB), which is comprised of endothelial cells with limited active transport across the cell and tight junctions in the paracellular space [87], is a major roadblock for the treatment of neurological disorders. The BBB limits the molecules that can pass from the circulation to the brain tissue to small molecules (<400 Da) with high lipid solubility, preventing almost all large molecule drugs from reaching the brain in therapeutic quantities [88]. When combined with microbubbles, low intensity ultrasound can be used to transiently open the BBB and allow the passage of agents that do not normally reach the brain tissue [89]. This has now been investigated in non-human primates [90,91],

including a thorough safety study using a commercial prototype array operating at 220 kHz (ExAblate4000 low-frequency system) and demonstrating repeat opening without negatively impacting cognition [91].

Ultrasound-mediated opening of the BBB (Figure 4) has shown potential in several preclinical disease models. Delivery of amyloid-beta antibodies to a mouse model of Alzheimer's disease has been shown to reduce plaque number and size [92]. FUS alone has also been shown to reduce plaque load, possibly by facilitating the delivery of endogenous immunoglobulins to the brain [93]. In addition to reducing plaque load, FUS alone has been found to positively impact cognition, promoting neurogenesis [94,95] and positively impacting memory in Alzheimer's transgenic mice [95]. Another potential application is for the treatment of Huntington's disease, which is caused by the mutation of the HTT gene. In mice, siRNA has been delivered to the brain using FUS, resulting in a decrease in HTT expression [79].

Finally, an interest in ultrasound neuromodulation has been revitalised long after early studies showed that ultrasound could induce reversible effects in cats [96]. In 2008, Tyler et al. showed *in vitro* that low intensity ultrasound could stimulate electrical potentials in brain tissue [97]. Since then a number of animal studies have been performed, eliciting a range of responses [98–100], including in non-human primates [101]. A study has also been performed transcranially in healthy human volunteers, which reported that ultrasound modulates evoked potentials and can lower the sensory detection threshold [102]. However, the mechanism by which low intensity ultrasound modulates brain activity is poorly understood. One limitation of the published animal studies is that the ultrasound focus has been much larger than the brain structures being targeted. One recent study has tried to address this and reduced the focal volume using ultrasound modulation [103]. There is still a large amount of work to be done to reveal the full potential and limitations of ultrasound neuromodulation.

Extremities

Applications of ultrasound in the extremities include sonothrombolysis for deep vein thrombosis (DVT) [104–106] or peripheral artery occlusion [104]. For peripheral occlusions ultrasound has been applied with a catheter approach and, similar to stroke trials, has been used in combination with a lytic agent [104,105]. Both the EkoSonic (EKOS Corporation, Bothell, WA) and the OmniWave (OmniSonics, Lakewood, NY) have regulatory approval in Europe and the USA for endovascular treatment of peripheral occlusions. In 2014 the EkoSonic system also received FDA approval for the treatment of pulmonary embolisms, using the same technique as for occlusions in the extremities. As an alternative to the catheter and lytic agent approach, a completely non-invasive approach using histotripsy pulses to break up clots has been demonstrated in pigs [106], but has not yet been investigated in humans.

Similar to the heart, shockwave therapy has been investigated in patients for treating the ischaemic injury resulting from peripheral artery disease, and a reduction in the

degree of stenosis and improvement in patient pain scores has been reported [107].

Low intensity, pulsed ultrasound (LIPUS) has also been shown to be effective for promoting bone healing [2]. LIPUS has been shown to improve healing rates for fresh fractures [2,108,109] and also appears to be effective in resolving delayed or non-unions [110,111]. The Exogen Ultrasound Bone Healing System (Bioventus, Durham, NC) is approved in Europe and North America for treating non-unions and fresh fractures excluding skull and vertebrae. Results suggest that the Exogen system is as effective as electromagnetic stimulation, but has the benefit of a shorter treatment time for each session [111].

Cosmetic

Finally, several cosmetic applications of ultrasound have been developed. Termed 'microfocused ultrasound' (MFU), ultrasound at frequencies around 4–7 MHz has been used to create small thermal coagulation zones at depths of a few mm in order to tighten the skin. This has been used in patients for face and neck tightening [112], and more specifically to treat laxity in the lower eyelids [113]. However, there is strong competition in these applications from other non-surgical treatments, such as laser technology. In one application, ultrasound has been used alongside laser facial resurfacing to enhance transdermal cosmeceutical delivery [114].Another cosmetic application that has been tested in humans is body sculpting, where high intensity FUS is used to ablate adipose tissue that is then later resorbed [115]. A randomised, sham-controlled body sculpting study found no difference in adverse events in the treated and sham groups at 24-week follow-up, suggesting that the treatment is safe [116].

Conclusion

Therapeutic ultrasound shows great potential for many clinical applications. To date, a number of applications have been clinically investigated in the abdomen, heart, brain and extremities. The number of new techniques and applications that are being developed in preclinical studies shows great promise for even wider adoption of ultrasound therapy. Moving forward, one challenge faced will be the need to translate developed methods into robust, affordable treatment platforms in order to ensure patient accessibility to ultrasound therapy.

Acknowledgements

Declaration of interest

References

1. Watson T. Ultrasound in contemporary physiotherapy practice. Ultrasonics 2008;48:321–9.
2. Heckman JD, Ryaby JP, McCabe J, Frey JJ, Kilcoyne RF. Acceleration of tibial fracture-healing by non-invasive, low-intensity pulsed ultrasound. J Bone Joint Surg Am 1994;76:26–34.
3. Bhojani N, Lingeman JE. Shockwave lithotripsy – New concepts and optimizing treatment parameters. Urol Clin North Am 2013;40:59–66.
4. Fry WJ, Fry FJ. Fundamental neurological research and human neurosurgery using intense ultrasound. IRE Trans Med Electron 1960;ME-7:166–81.
5. Hynynen K, Jolesz FA. Demonstration of potential noninvasive ultrasound brain therapy through an intact skull. Ultrasound Med Biol 1998;24:275–83.
6. Kennedy JE. High-intensity focused ultrasound in the treatment of solid tumours. Nat Rev Cancer 2005;5:321–7.
7. Al-Bataineh O, Jenne J, Huber P. Clinical and future applications of high intensity focused ultrasound in cancer. Cancer Treat Rev 2012;38:346–53.
8. Sokka SD, King R, Hynynen K. MRI-guided gas bubble enhanced ultrasound heating in in vivo rabbit thigh. Phys Med Biol 2003;48:223–41.
9. Guthkelch AN, Carter LP, Cassady JR, Hynynen KH, Iacono RP, Johnson PC, et al. Treatment of malignant brain tumors with focused ultrasound hyperthermia and radiation: Results of a phase I trial. J Neurooncol 1991;10:271–84.
10. Staruch R, Chopra R, Hynynen K. Localised drug release using MRI-controlled focused ultrasound hyperthermia. Int J Hyperthermia 2011;27:156–71.
11. Haupt G. Use of extracorporeal shock waves in the treatment of pseudarthrosis, tendinopathy and other orthopedic diseases. J Urol 1997;158:4–11.
12. Crum LA. Cavitation microjets as a contributory mechanism for renal calculi disintegration in ESWL. J Urol 1988;140:1587–90.
13. Church CC. A theoretical study of cavitation generated by an extracorporeal shock wave lithotripter. J Acoust Soc Am 1989;86:215–27.
14. Stewart EA. Uterine fibroids. Lancet 2001;357:293–8.
15. Tempany CMC, Stewart EA, McDannold N, Quade BJ, Jolesz FA, Hynynen K. MR imaging-guided focused ultrasound surgery of uterine leiomyomas: A feasibility study. Radiology 2003;226:897–905.
16. McDannold N, Tempany CM, Fennessy FM, So MJ, Rybicki FJ, Stewart EA, et al. Uterine leiomyomas: MR imaging-based thermometry and thermal dosimetry during focused ultrasound thermal ablation. Radiology 2006;240:263–72.
17. Stewart EA, Gedroyc WMW, Tempany CMC, Quade BJ, Inbar Y, Ehrenstein T, et al. Focused ultrasound treatment of uterine fibroid tumors: Safety and feasibility of a noninvasive thermoablative technique. Am J Obstet Gynecol 2003;189:48–54.
18. Hindley J, Gedroyc WM, Regan L, Stewart E, Tempany C, Hynyen K, et al. MRI guidance of focused ultrasound therapy of uterine fibroids: Early results. Am J Roentgenol 2004;183:1713–19.
19. Park MJ, Kim YS, Rhim H, Lim HK. Safety and therapeutic efficacy of complete or near-complete ablation of symptomatic uterine fibroid tumors by MR imaging-guided high-intensity focused US therapy. J Vasc Interv Radiol 2014;25:231–9.
20. Qin J, Chen JY, Zhao WP, Hu L, Chen WZ, Wang ZB. Outcome of unintended pregnancy after ultrasound-guided high-intensity focused ultrasound ablation of uterine fibroids. Int J Gynaecol Obstet 2012;117:273–7.
21. Gorny KR, Woodrum DA, Brown DL, Henrichsen TL, Weaver AL, Amrami KK, et al. Magnetic resonance-guided focused ultrasound of uterine leiomyomas: Review of a 12-month outcome of 130 clinical patients. J Vasc Interv Radiol 2011;22:857–64.
22. Voogt MJ, van Stralen M, Ikink ME, Deckers R, Vincken KL, Bartels LW, et al. Targeted vessel ablation for more efficient magnetic resonance-guided high-intensity focused ultrasound ablation of uterine fibroids. Cardiovasc Intervent Radiol 2012;35:1205–10.
23. Kong CY, Meng L, Omer ZB, Swan JS, Srouji S, Gazelle GS, et al. MRI-guided focused ultrasound surgery for uterine fibroid

treatment: A cost-effectiveness analysis. Am J Roentgenol 2014; 203:361–71.

24. Arleo EK, Khilnani NM, Ng A, Min RJ. Features influencing patient selection for fibroid treatment with magnetic resonance-guided focused ultrasound. J Vasc Interv Radiol 2007;18:681–5.

25. Zaher S, Gedroyc WM, Regan L. Patient suitability for magnetic resonance guided focused ultrasound surgery of uterine fibroids. Eur J Obstet Gynecol Reprod Biol 2009;143:98–102.

26. Vaezy S, Martin R, Schmiedl U, Caps M, Taylor S, Beach K, et al. Liver hemostasis using high-intensity focused ultrasound. Ultrasound Med Biol 1997;23:1413–20.

27. Vaezy S, Martin R, Keilman G, Kaczkowski P, Chi E, Yazaji E, et al. Control of splenic bleeding by using high intensity ultrasound. J Trauma 1999;47:521–5.

28. Hwang JH, Vaezy S, Martin RW, Cho MY, Noble ML, Crum LA, et al. High-intensity focused US: A potential new treatment for GI bleeding. Gastrointest Endosc 2003;58:111–15.

29. Zhao X, Li L, Zhao H, Li T, Wu S, Zhong Y, et al. Liver haemostasis using microbubble-enhanced ultrasound at a low acoustic intensity. Eur Radiol 2012;22:379–86.

30. Feng G, Liu J, Zhao X, Wei J, Ou W, Xiao S, et al. Hemostatic effects of microbubble-enhanced low-intensity ultrasound in a liver avulsion injury model. PLoS One 2014;9:e95589.

31. Chen S, Ding JH, Bekeredjian R, Yang BZ, Shohet RV, Johnston SA, et al. Efficient gene delivery to pancreatic islets with ultrasonic microbubble destruction technology. Proc Natl Acad Sci USA 2006;103:8469–74.

32. Chen S, Shimoda M, Wang MY, Ding J, Noguchi H, Matsumoto S, et al. Regeneration of pancreatic islets in vivo by ultrasound-targeted gene therapy. Gene Ther 2010;17:1411–20.

33. Ninet J, Roques X, Seitelberger R, Deville C, Pomar JL, Robin J, et al. Surgical ablation of atrial fibrillation with off-pump, epicardial, high-intensity focused ultrasound: Results of a multi-center trial. J Thorac Cardiovasc Surg 2005;130:803–9.

34. Mitnovetski S, Almeida AA, Goldstein J, Pick AW, Smith JA. Epicardial high-intensity focused ultrasound cardiac ablation for surgical treatment of atrial fibrillation. Heart Lung Circ 2009;18: 28–31.

35. Davies EJ, Bazerbashi S, Asopa S, Haywood G, Dalrymple-Hay M. Long-term outcomes following high intensity focused ultrasound ablation for atrial fibrillation. J Card Surg 2014;29:101–7.

36. Schmidt B, Antz M, Ernst S, Ouyang F, Falk P, Chun JKR, et al. Pulmonary vein isolation by high-intensity focused ultrasound: First-in-man study with a steerable balloon catheter. Heart Rhythm 2007;4:575–84.

37. Schmidt B, Chun KR, Metzner A, Fuernkranz A, Ouyang F, Kuck KH. Pulmonary vein isolation with high-intensity focused ultra-sound: Results from the HIFU 12F study. Europace 2009;11: 1281–8.

38. Borchert B, Lawrenz T, Hansky B, Stellbrink C. Lethal atrioeso-phageal fistula after pulmonary vein isolation using high-intensity focused ultrasound (HIFU). Heart Rhythm 2008;5:145–8.

39. Neven K, Schmidt B, Metzner A, Otomo K, Nuyens D, De Potter T, et al. Fatal end of a safety algorithm for pulmonary vein isolation with use of high-intensity focused ultrasound. Circ Arrhythm Electrophysiol 2010;3:260–5.

40. Yin X, Epstein LM, Hynynen K. Noninvasive transesophageal cardiac thermal ablation using a 2-D focused, ultrasound phased array: A simulation study. IEEE Trans Ultrason Ferroelectr Freq Control 2006;53:1138–49.

41. Pichardo S, Hynynen K. Circumferential lesion formation around the pulmonary veins in the left atrium with focused ultrasound using a 2D-array endoesophageal device: A numerical study. Phys Med Biol 2007;52:4923–42.

42. Werner J, Park EJ, Lee H, Francischelli D, Smith NB. Feasibility of in vivo transesophageal cardiac ablation using a phased ultrasound array. Ultrasound Med Biol 2010;36:752–60.

43. Constanciel E, N'Djin W, Bessière F, Pioche M, Chevalier P, Chapelon JY, et al. Ultrasound-guided transesophageal HIFU exposures for atrial fibrillation treatment: First animal experiment. IRBM 2013;34:315–18.

44. Wu Q, Zhou Q, Zhu Q, Rong S, Wang Q, Guo R, et al. Noninvasive cardiac arrhythmia therapy using high-intensity focused ultrasound (HIFU) ablation. Int J Cardiol 2013;166:e28–30.

45. Rong S, Woo K, Zhou Q, Zhu Q, Wu Q, Wang Q, et al. Septal ablation induced by transthoracic high-intensity focused ultrasound in canines. J Am Soc Echocardiogr 2013;26:1228–34.

46. Hynynen K, Dennie J, Zimmer JE, Simmons WN, He DS, Marcus FI, et al. Cylindrical ultrasonic transducers for cardiac catheter ablation. IEEE Trans Biomed Eng 1997;44:144–51.

47. Koruth JS, Dukkipati S, Carrillo RG, Coffey J, Teng J, Eby TB, et al. Safety and efficacy of high-intensity focused ultrasound atop coronary arteries during epicardial catheter ablation. J Cardiovasc Electrophysiol 2011;22:1274–80.

48. Carias M, Hynynen K. The evaluation of steerable ultrasonic catheters for minimally invasive MRI-guided cardiac ablation. Magn Reson Med 2014;72:591–8.

49. Wilber DJ. Catheter ablation of ventricular tachycardia: Two decades of progress. Heart Rhythm 2008;5:S59–63.

50. Smith NB, Hynynen K. The feasibility of using focused ultrasound for transmyocardial revascularization. Ultrasound Med Biol 1998; 24:1045–54.

51. Zuoziene G, Laucevicius A, Leibowitz D. Extracorporeal shock-wave myocardial revascularization improves clinical symptoms and left ventricular function in patients with refractory angina. Coron Artery Dis 2012;23:62–7.

52. Nishida T, Shimokawa H, Oi K, Tatewaki H, Uwatoku T, Abe K, et al. Extracorporeal cardiac shock wave therapy markedly ameliorates ischemia-induced myocardial dysfunction in pigs in vivo. Circulation 2004;110:3055–61.

53. Vasyuk YA, Hadzegova AB, Shkolnik EL, Kopeleva MV, Krikunova OV, Iouchtchouk EN, et al. Initial clinical experience with extracorporeal shock wave therapy in treatment of ischemic heart failure. Congest Heart Fail 2010;16:226–30.

54. Wang Y, Guo T, Ma TK, Cai HY, Tao SM, Peng YZ, et al. A modified regimen of extracorporeal cardiac shock wave therapy for treatment of coronary artery disease. Cardiovasc Ultrasound 2012; 10:35.

55. Assmus B, Walter DH, Seeger FH, Leistner DM, Steiner J, Ziegler I, et al. Effect of shock wave-facilitated intracoronary cell therapy on LVEF in patients with chronic heart failure: The CELLWAVE randomized clinical trial. JAMA 2013;309: 1622–31.

56. Aicher A, Heeschen C, Sasaki KI, Urbich C, Zeiher AM, Dimmeler S. Low-energy shock wave for enhancing recruitment of endothelial progenitor cells: A new modality to increase efficacy of cell therapy in chronic hind limb ischemia. Circulation 2006;114:2823–30.

57. Miller DL, Dou C, Owens GE, Kripfgans OD. Optimization of ultrasound parameters of myocardial cavitation microlesions for therapeutic application. Ultrasound Med Biol 2014;40:1228–36.

58. Miller RM, Kim Y, Lin KW, Cain CA, Owens GE, Xu Z. Histotripsy cardiac therapy system integrated with real-time motion correction. Ultrasound Med Biol 2013;39:2362–73.

59. Fujii H, Sun Z, Li SH, Wu J, Fazel S, Weisel RD, et al. Ultrasound-targeted gene delivery induces angiogenesis after a myocardial infarction in mice. JACC Cardiovasc Imaging 2009;2:869–79.

60. Fujii H, Li SH, Wu J, Miyagi Y, Yau TM, Rakowski H, et al. Repeated and targeted transfer of angiogenic plasmids into the infarcted rat heart via ultrasound targeted microbubble destruction enhances cardiac repair. Eur Heart J 2011;32:2075–84.

61. Dalecki D, Raeman CH, Child SZ, Carstensen EL. Effects of pulsed ultrasound on the frog heart: III. The radiation force mechanism. Ultrasound Med Biol 1997;23:275–85.

62. Rota C, Raeman CH, Child SZ, Dalecki D. Detection of acoustic cavitation in the heart with microbubble contrast agents in vivo: A mechanism for ultrasound-induced arrhythmias. J Acoust Soc Am 2006;120:2958–64.

63. Miller DL, Dou C, Lucchesi BR. Are ECG premature complexes induced by ultrasonic cavitation electrophysiological responses to irreversible cardiomyocyte injury? Ultrasound Med Biol 2011;37: 312–20.

64. Dalecki D, Keller BB, Carstensen EL, Neel DS, Palladino JL, Noordergraaf A. Thresholds for premature ventricular contractions in frog hearts exposed to lithotripter fields. Ultrasound Med Biol 1991;17:341–6.

65. Livneh A, Kimmel E, Kohut AR, Adam D. Extracorporeal acute cardiac pacing by high intensity focused ultrasound. Prog Biophys Mol Biol 2014;115:140–53.

66. Clement GT, Hynynen K. A non-invasive method for focusing ultrasound through the human skull. Phys Med Biol 2002;47: 1219–36.

67. Aubry JF, Tanter M, Pernot M, Thomas JL, Fink M. Experimental demonstration of noninvasive transskull adaptive focusing based on prior computed tomography scans. J Acoust Soc Am 2003;113: 84–93.

68. Clement GT, White J, Hynynen K. Investigation of a large-area phased array for focused ultrasound surgery through the skull. Phys Med Biol 2000;45:1071–83.

69. Pernot M, Aubry JF, Tanter M, Thomas JL, Fink M. High power transcranial beam steering for ultrasonic brain therapy. Phys Med Biol 2003;48:2577–89.

70. Martin E, Jeanmonod D, Morel A, Zadicario E, Werner B. High-intensity focused ultrasound for noninvasive functional neurosurgery. Ann Neurol 2009;66:858–61.

71. Jeanmonod D, Werner B, Morel A, Michels L, Zadicario E, Schiff G, et al. Transcranial magnetic resonance imaging-guided focused ultrasound: Noninvasive central lateral thalamotomy for chronic neuropathic pain. Neurosurg Focus 2012;32:E1.

72. Lipsman N, Schwartz ML, Huang Y, Lee L, Sankar T, Chapman M, et al. MR-guided focused ultrasound thalamotomy for essential tremor: A proof-of-concept study. Lancet Neurol 2013; 12:462–8.

73. Elias WJ, Huss D, Voss T, Loomba J, Khaled M, Zadicario E, et al. A pilot study of focused ultrasound thalamotomy for essential tremor. N Engl J Med 2013;369:640–8.

74. Magara A, Bühler R, Moser D, Kowalski M, Pourtehrani P, Jeanmonod D. First experience with MR-guided focused ultrasound in the treatment of Parkinson's disease. J Therapeut Ultrasound 2014;2:11.

75. Alexandrov AV, Demchuk AM, Burgin WS, Robinson DJ, Grotta JC, CLOTBUST Investigators. Ultrasound-enhanced thrombolysis for acute ischemic stroke: Phase I. Findings of the CLOTBUST trial. J Neuroimaging 2004;14:113–17.

76. Daffertshofer M, Gass A, Ringleb P, Sitzer M, Sliwka U, Els T, et al. Transcranial low-frequency ultrasound-mediated thrombolysis in brain ischemia: Increased risk of hemorrhage with combined ultrasound and tissue plasminogen activator: Results of a phase II clinical trial. Stroke 2005;36:1441–6.

77. Molina CA, Ribo M, Rubiera M, Montaner J, Santamarina E, Delgado-Mederos R, et al. Microbubble administration accelerates clot lysis during continuous 2-MHz ultrasound monitoring in stroke patients treated with intravenous tissue plasminogen activator. Stroke 2006;37:425–9.

78. NINDS. Tissue plasminogen activator for acute ischemic stroke. The National Institute of Neurological Disorders and Stroke rt-PA Stroke Study Group. N Engl J Med 1995;333:1581–7.

79. Burgess A, Huang Y, Waspe AC, Ganguly M, Goertz DE, Hynynen K. High-intensity focused ultrasound (HIFU) for dissolution of clots in a rabbit model of embolic stroke. PLoS One 2012; 7:e42311.

80. Hölscher T, Ahadi G, Fisher D, Zadicario E, Voie A. MR-guided focused ultrasound for acute stroke: A rabbit model. Stroke 2013; 44:S58–60.

81. Culp WC, Flores R, Brown AT, Lowery JD, Roberson PK, Hennings LJ, et al. Successful microbubble sonothrombolysis without tissue-type plasminogen activator in a rabbit model of acute ischemic stroke. Stroke 2011;42:2280–5.

82. Pajek D, Burgess A, Huang Y, Hynynen K. High-intensity focused ultrasound sonothrombolysis: The use of perfluorocarbon droplets to achieve clot lysis at reduced acoustic power. Ultrasound Med Biol 2014;40:2151–61.

83. Wright C, Hynynen K, Goertz D. In vitro and in vivo high-intensity focused ultrasound thrombolysis. Invest Radiol 2012;47: 217–25.

84. Harnof S, Zibly Z, Hananel A, Monteith S, Grinfeld J, Schiff G, et al. Potential of magnetic resonance-guided focused ultrasound for intracranial hemorrhage: An in vivo feasibility study. J Stroke Cerebrovasc Dis 2014;23:1585–91.

85. Wang HB, Yang L, Wu J, Sun L, Wu J, Tian H, et al. Reduced ischemic injury after stroke in mice by angiogenic gene delivery via ultrasound-targeted microbubble destruction. J Neuropathol Exp Neurol 2014;73:548–58.

86. Wu SK, Yang MT, Kang KH, Liou HC, Lu DH, Fu WM, et al. Targeted delivery of erythropoietin by transcranial focused ultrasound for neuroprotection against ischemia/reperfusion-induced neuronal injury: A long-term and short-term study. PLoS One 2014;9:e90107.

87. Rubin LL, Staddon JM. The cell biology of the blood–brain barrier. Annu Rev Neurosci 1999;22:11–28.

88. Pardridge WM. The blood–brain barrier: Bottleneck in brain drug development. NeuroRx 2005;2:3–14.

89. Hynynen K, McDannold N, Vykhodtseva N, Jolesz FA. Noninvasive MR imaging-guided focal opening of the blood–brain barrier in rabbits. Radiology 2001;220:640–6.

90. Marquet F, Tung YS, Teichert T, Ferrera VP, Konofagou EE. Noninvasive, transient and selective blood–brain barrier opening in non-human primates in vivo. PLoS One 2011;6:e22598.

91. McDannold N, Arvanitis CD, Vykhodtseva N, Livingstone MS. Temporary disruption of the blood–brain barrier by use of ultrasound and microbubbles: Safety and efficacy evaluation in rhesus macaques. Cancer Res 2012;72:3652–63.

92. Jordão JF, Ayala-Grosso CA, Markham K, Huang Y, Chopra R, McLaurin J, et al. Antibodies targeted to the brain with image-guided focused ultrasound reduces amyloid-beta plaque load in the TgCRND8 mouse model of Alzheimer's disease. PLoS One 2010; 5:e10549.

93. Jordão JF, Thévenot E, Markham-Coultes K, Scarcelli T, Weng YQ, Xhima K, et al. Amyloid-β plaque reduction, endogenous antibody delivery and glial activation by brain-targeted transcranial focused ultrasound. Exp Neurol 2013;248: 16–29.

94. Scarcelli T, Jordão JF, O'Reilly MA, Ellens N, Hynynen K, Aubert I. Stimulation of hippocampal neurogenesis by transcranial focused ultrasound and microbubbles in adult mice. Brain Stimul 2014;7:304–7.

95. Burgess A, Dubey S, Yeung S, Hough O, Eterman N, Aubert I, et al. Alzheimer's disease in a mouse model: MR imaging guided focused ultrasound targeted to the hippocampus opens the blood–brain barrier and improves pathological abnormalities and behavior. Radiology 2014;273(3):736–745.

96. Fry FJ, Ades HW, Fry WJ. Production of reversible changes in the central nervous system by ultrasound. Science 1958;127: 83–4.

97. Tyler WJ, Tufail Y, Finsterwald M, Tauchmann ML, Olson EJ, Majestic C. Remote excitation of neuronal circuits using low-intensity, low-frequency ultrasound. PLoS One 2008;3:e3511.

98. Tufail Y, Matyushov A, Baldwin N, Tauchmann ML, Georges J, Yoshihiro A, et al. Transcranial pulsed ultrasound stimulates intact brain circuits. Neuron 2010;66:681–94.

99. Yoo SS, Kim H, Min BK, Franck E, Park S. Transcranial focused ultrasound to the thalamus alters anesthesia time in rats. Neuroreport 2011;22:783–7.

100. Younan Y, Deffieux T, Larrat B, Fink M, Tanter M, Aubry JF. Influence of the pressure field distribution in transcranial ultrasonic neurostimulation. Med Phys 2013;40:082902.

101. Deffieux T, Younan Y, Wattiez N, Tanter M, Pouget P, Aubry JF. Low-intensity focused ultrasound modulates monkey visuomotor behavior. Curr Biol 2013;23:2430–3.

102. Legon W, Sato TF, Opitz A, Mueller J, Barbour A, Williams A, et al. Transcranial focused ultrasound modulates the activity of primary somatosensory cortex in humans. Nat Neurosci 2014;17: 322–9.

103. Mehic E, Xu JM, Caler CJ, Coulson NK, Moritz CT, Mourad PD. Íncreased anatomical specificity of neuromodulation via modulated focused ultrasound. PLoS One 2014;9:e86939.

104. Crouch SD, Hill D, Bridwell D. New technology for the treatment of peripheral arterial and venous occlusions: Ultrasound accelerated thrombolysis. J Radiol Nursing 2008;27:14–21.

105. Grommes J, Strijkers R, Greiner A, Mahnken AH, Wittens CHA. Safety and feasibility of ultrasound-accelerated catheter-directed thrombolysis in deep vein thrombosis. Eur J Vasc Endovasc Surg 2011;41:526–32.

106. Maxwell AD, Owens G, Gurm HS, Ives K, Myers Jr DD, Xu Z. Noninvasive treatment of deep venous thrombosis using pulsed ultrasound cavitation therapy (histotripsy) in a porcine model. J Vasc Interv Radiol 2011;22:369–77.

107. Ciccone MM, Notarnicola A, Scicchitano P, Sassara M, Carbonara S, Maiorano M, et al. Shockwave therapy in patients with peripheral artery disease. Adv Ther 2012;29:698–707.

108. Kristiansen TK, Ryaby JP, McCabe J, Frey JJ, Roe LR. Accelerated healing of distal radial fractures with the use of specific, low-intensity ultrasound. A multicenter, prospective, randomized, double-blind, placebo-controlled study. J Bone Joint Surg Am 1997;79:961–73.

109. Kinami Y, Noda T, Ozaki T. Efficacy of low-intensity pulsed ultrasound treatment for surgically managed fresh diaphyseal fractures of the lower extremity: Multi-center retrospective cohort study. J Orthop Sci 2013;18:410–18.

110. Schofer MD, Block JE, Aigner J, Schmelz A. Improved healing response in delayed unions of the tibia with low-intensity pulsed ultrasound: Results of a randomized sham-controlled trial. BMC Musculoskelet Disord 2010;11:229.

111. Roussignol X, Currey C, Duparc F, Dujardin F. Indications and results for the Exogen™ ultrasound system in the management of non-union: A 59-case pilot study. Orthop Traumatol Surg Res 2012;98:206–13.

112. Fabi SG, Goldman MP. Retrospective evaluation of micro-focused ultrasound for lifting and tightening the face and neck. Dermatol Surg 2014;40:569–75.

113. Suh DH, Oh YJ, Lee SJ, Rho JH, Song KY, Kim NI, et al. An intense-focused ultrasound tightening for the treatment of infraorbital laxity. J Cosmet Laser Ther 2012;14:290–5.

114. Trelles MA, Leclere FM, Martinez-Carpio PA. Fractional carbon dioxide laser and acoustic-pressure ultrasound for transepidermal delivery of cosmeceuticals: A novel method of facial rejuvenation. Aesthetic Plast Surg 2013;37:965–72.

115. Shalom A, Wiser I, Brawer S, Azhari H. Safety and tolerability of a focused ultrasound device for treatment of adipose tissue in subjects undergoing abdominoplasty: A placebo-control pilot study. Dermatol Surg 2013;39:744–51.

116. Jewell ML, Weiss RA, Baxter RA, Cox SE, Dover JS, Donofrio LM, et al. Safety and tolerability of high-intensity focused ultrasonography for noninvasive body sculpting: 24-week data from a randomized, sham-controlled study. Aesthet Surg J 2012; 32:868–76.